

The Appendicular Skeleton:
 The Pectoral Girdle & Upper Limb
 The Pelvic Girdle & Lower Limb

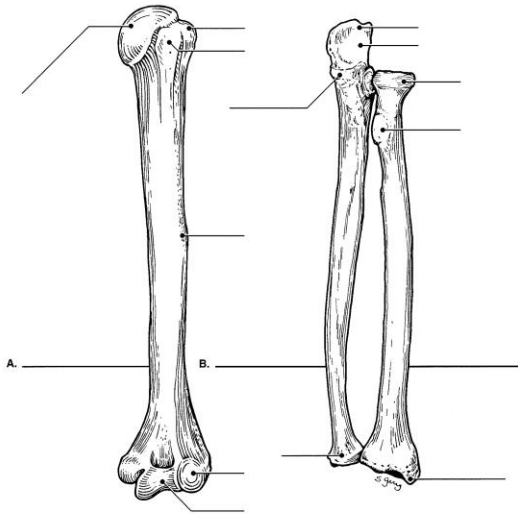

Figure 5-9

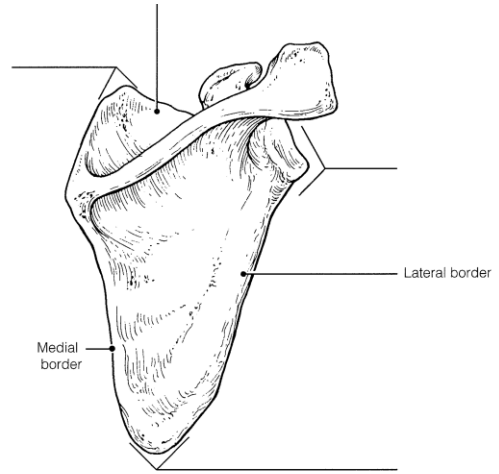

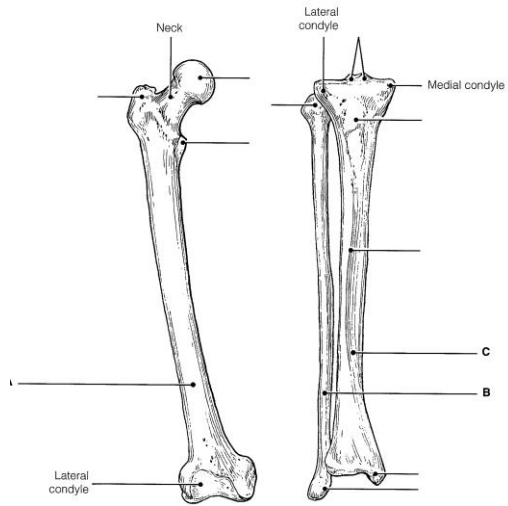

Figure 5-12

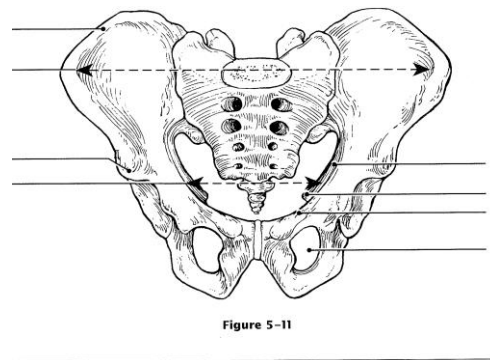

Figure 5-11