Bones of the Skull
Inferior View





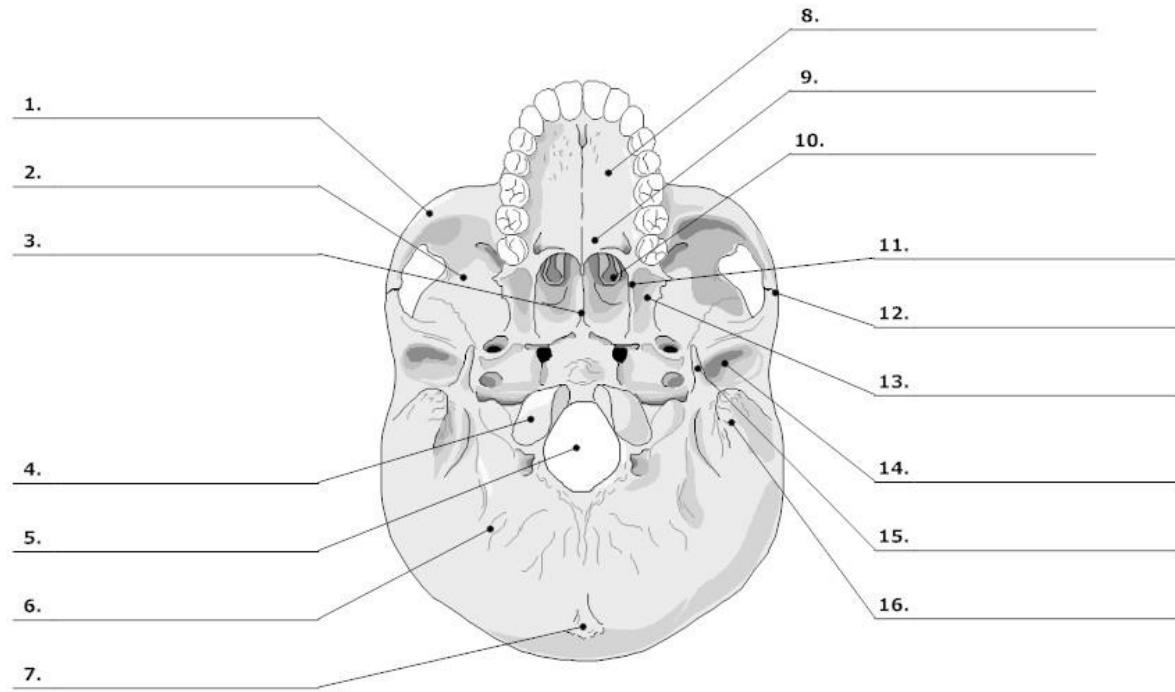

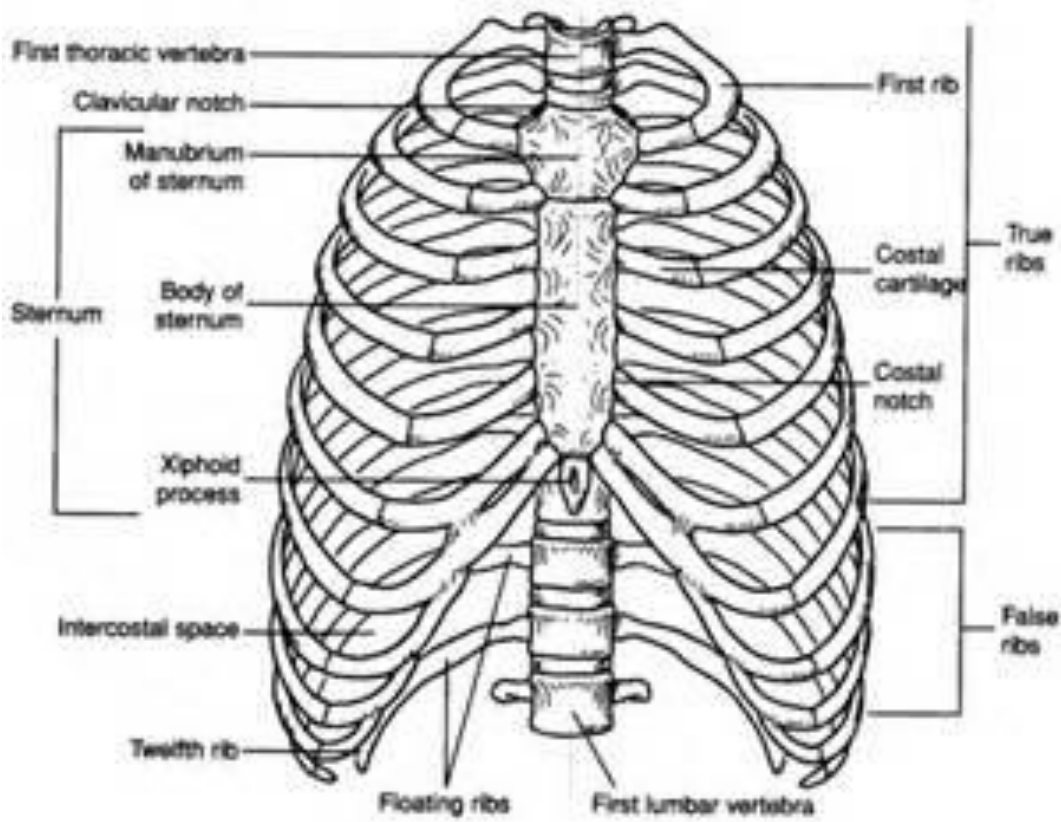

(a)

Figure 6-6. (a) The rib cage, anterior view.

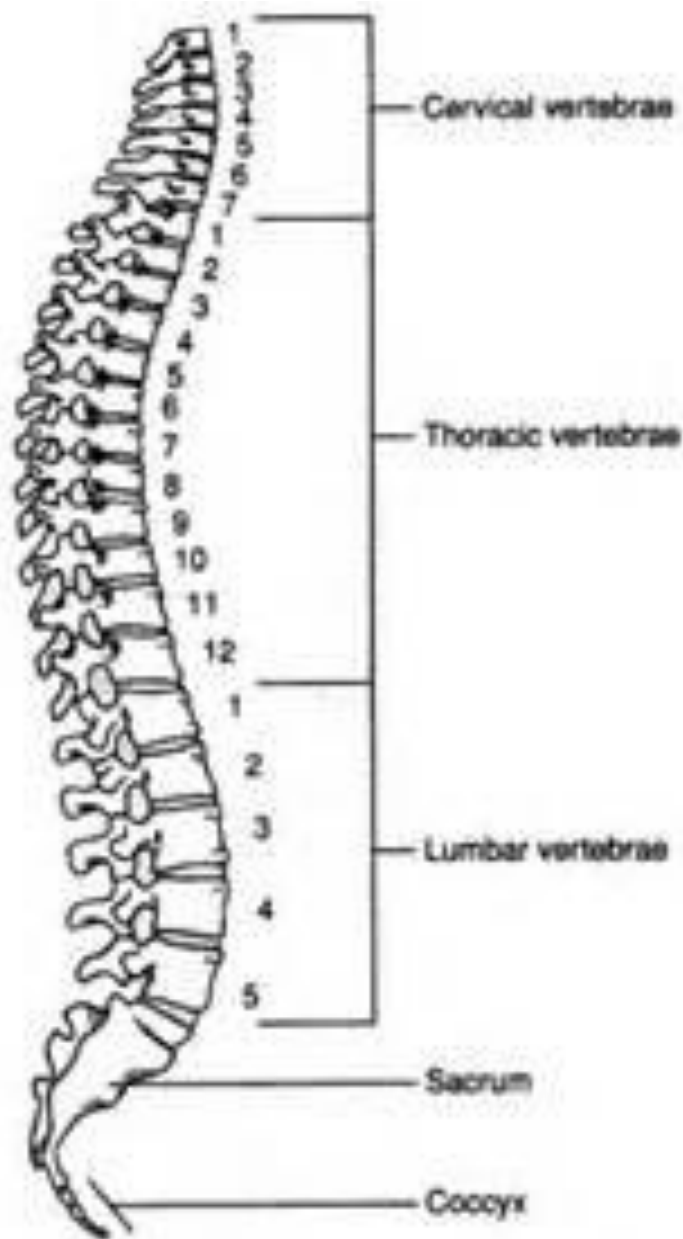

Figure 6-4. A lateral view of the vertebral column.